REVIEW ARTICLE

OPTICAL COHERENCE TOMOGRAPHY AND OPTICAL COHERENCE TOMOGRAPHY ANGIOGRAPHY IN OPHTHALMOLOGY

Katarzyna PACZWA, Joanna GOŁĘBIEWSKA

[1] Department of Ophthalmology, Military Institute of Aviation Medicine, Warsaw, Poland

Source of support: Own sources

Author's address: K. Paczwa, Department of Ophthalmology, Military Institute of Aviation Medicine, Krasińskiego 54/56 Street, 01-755 Warsaw, Poland, e-mail: kasiapaczwa@gmail.com

Abstract: Optical coherence tomography is a non-invasive method of imagining the anterior and the posterior segment of the eye. It is commonly used in ophthalmic practice to diagnose and monitor various pathologies of the eyeball. Optical coherence tomography angiography (OCTA) is a useful tool to visualize the entire retinal and choroidal microvasculature, allowing the assessment of retinal perfusion without intravenous dye administration.

Keywords: OCT, OCTA, optical coherence tomography, optical coherence tomography angiography

INTRODUCTION

The first reports on optical coherence tomography appeared in 1990 from the laboratory of Professor James Fujimoto from Massachusetts Institute of Technology [6,7]. Optical coherence tomography (OCT) is a non-invasive imaging method based on optical scanning. It is an interferometric technique that uses near-infrared light. The principle of action of OCT is based on the interferometric measurement of the scattering or reflection of a light beam with low coherence from individual structures of the eyeball [22]. It allows the detailed assessment of the layered structure of the tissue; therefore, this method is called „in vivo optical biopsy" (see Fig. 1).

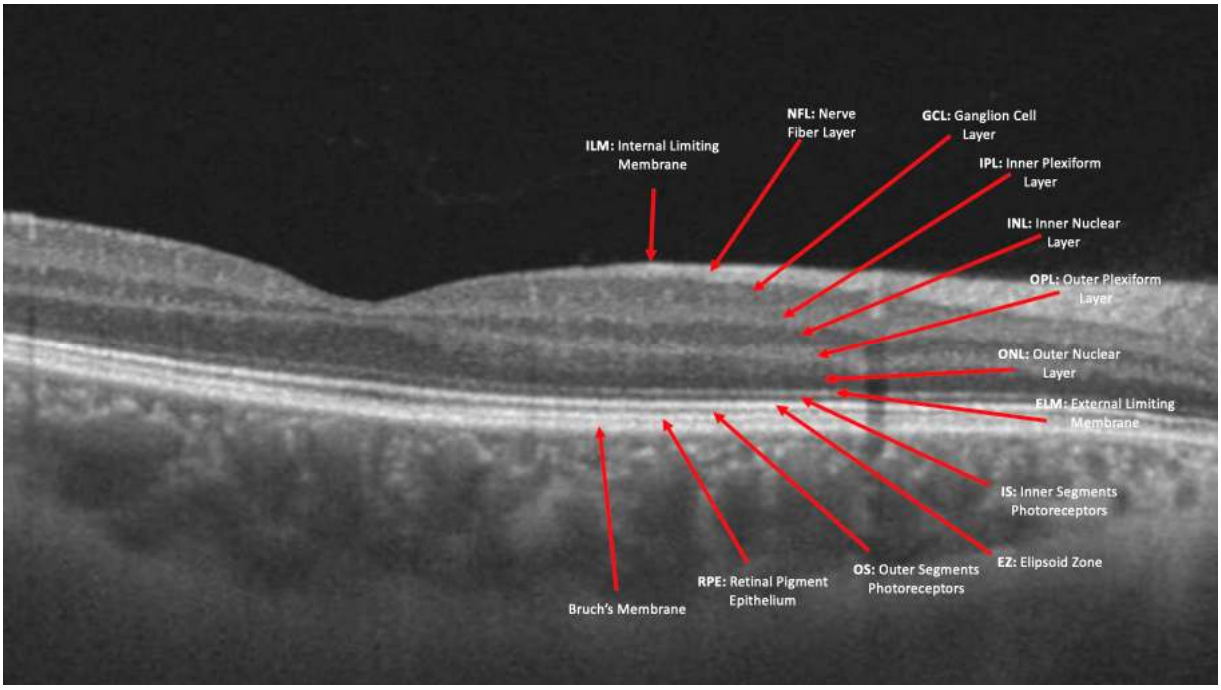

Fig. 1. Normal macula in OCT B-scan.

OPTICAL COHERENCE TOMOGRAPHY

In the following years, the OCT developed intensively and number of clinical publications appeared on the use of OCT in various pathologies of the anterior and posterior segment of the eye [1,3,10,12,15,17,18]. OCT is commonly used in everyday ophthalmic practice and is the most frequently ordered examination in the diagnosis of macular diseases such as age-related macular degeneration, central serous chorioretinopathy, epiretinal membrane and diabetic retinopathy (see Fig. 2 and Fig. 3).

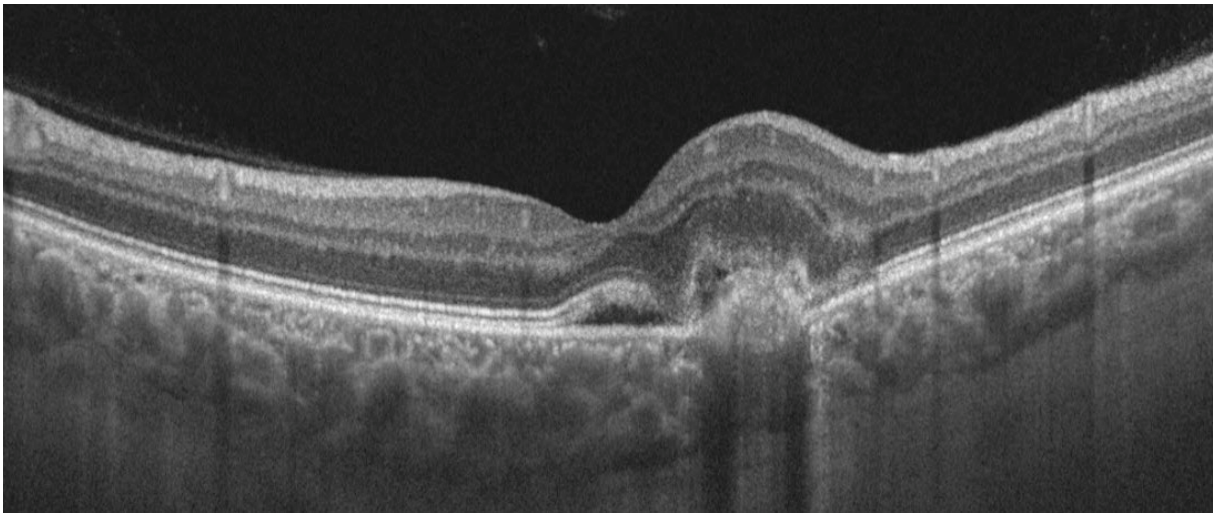

Fig. 2. OCT- B scan shows thickening of the retina, large drusen, subretinal fluid in a patient with AMD.

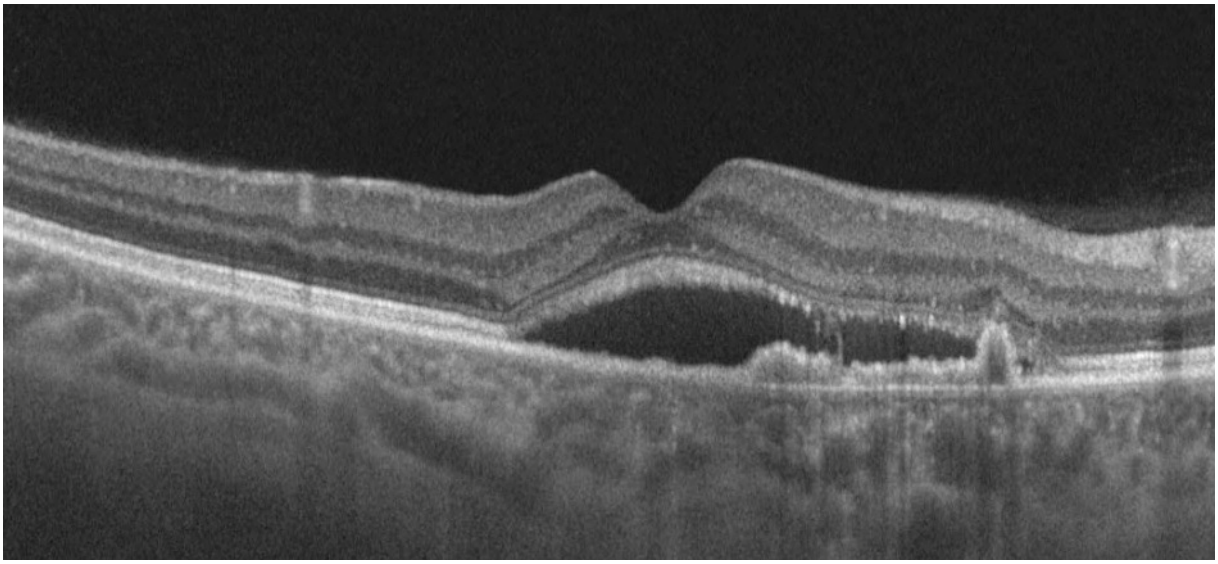

Fig. 3. OCT- B scan shows subretinal fluid in patient with central serous chorioretinopathy.

Moreover, OCT is being commonly used to diagnose and monitor glaucoma patients. The examination provides assessment of the thickness of the peripapillary nerve fibers, optic disc parameters and thickness of retinal ganglion cells (see Fig. 4).

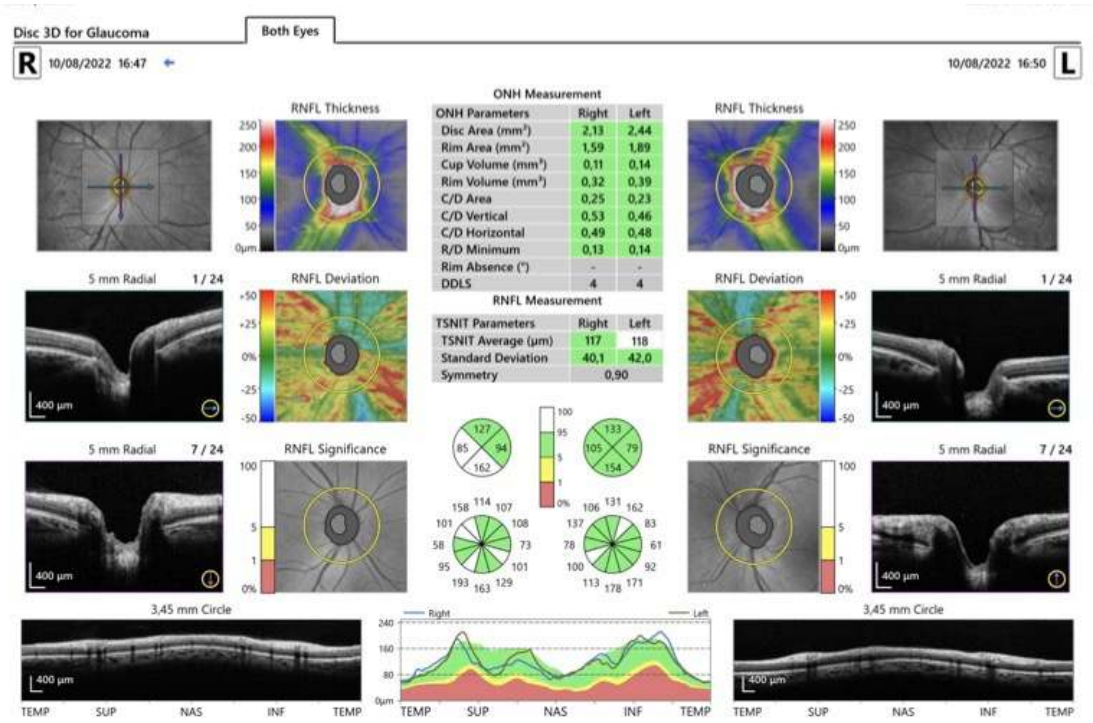

Fig. 4. OCT scan in a glaucoma patient.

OPTICAL COHERENCE TOMOGRAPHY ANGIOGRAPHY

Conventional OCT enables a detailed assessment of the structure of the retina but does not allow the assessment of the retinal circulation. Since the 1960s, fluorescein angiography

(FA) has been the “gold standard” in retinal vasculature assessment [16]. This method enables visualization of even slight vascular pathologies of the posterior pole and retinal periphery. The main limitation of this technique is the necessity of intravenous dye administration (see Fig. 5).

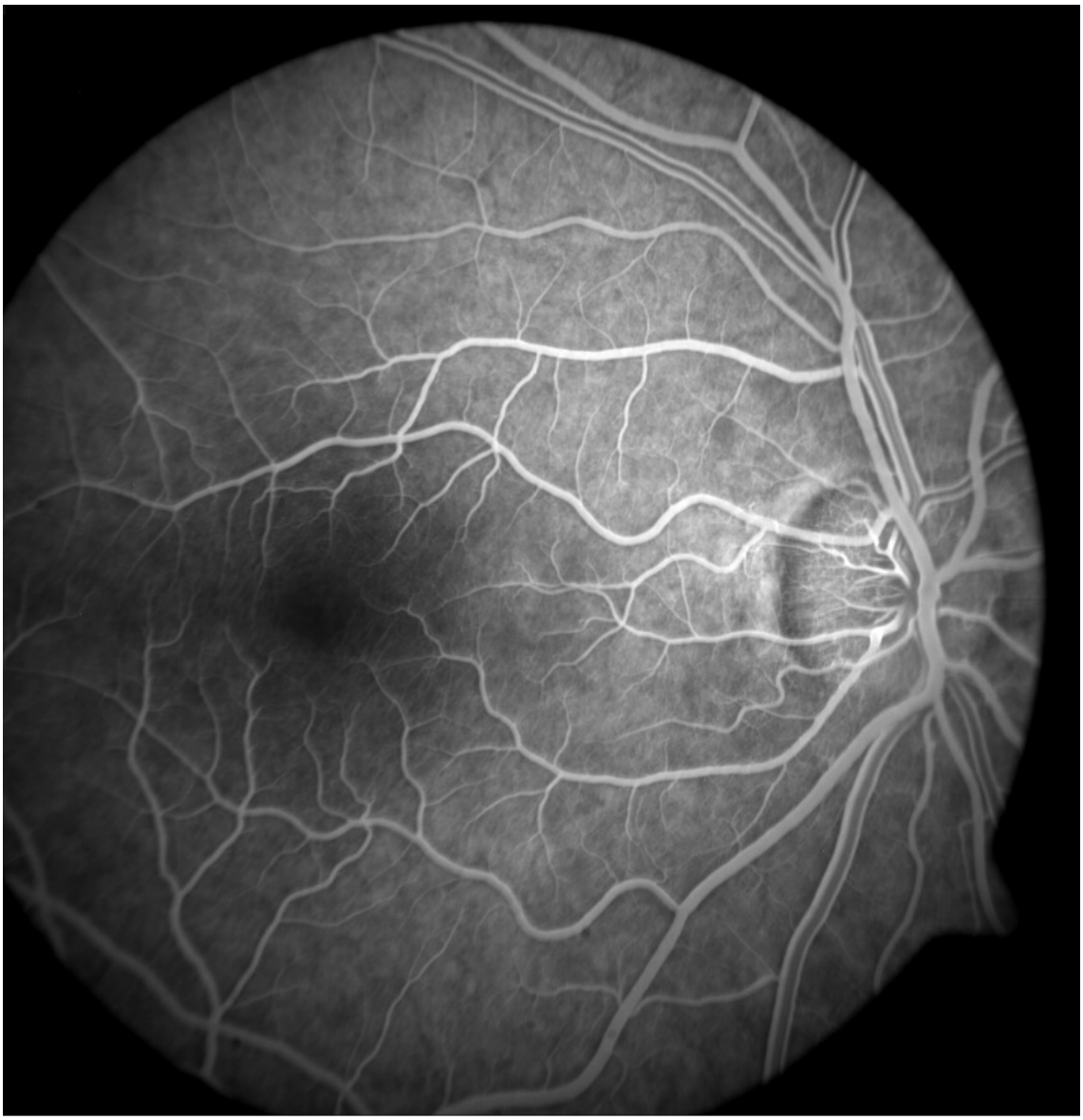

Fig. 5. Fluorescein angiography image showing normal flow in retinal vessels.

Optical coherence tomography angiography (OCTA) is a new, non-invasive tool that delivers highly detailed, three-dimensional images of the entire microvasculature of the retina and choroid, providing retinal perfusion assessment without intravenous dye injection [14,19]. OCTA is a development of en face OCT and the latest method that allows visualization of blood flow in the retinal vessels and choriocapillaris. Split spectrum amplitude decorrelation angiography (SSADA) is the basis of OCTA. It identifies the retinal vessels by detecting and

measuring the movement of blood cells in the vessels, which allows to distinguish stationary tissue from blood flow [8]. The slowest flow that can be detected is determined by the time between consecutive B–scans. In the case of atrophy or occlusion of the vessels, the flow in the capillaries or choriocapillaris may be below the threshold of sensitivity and is then not visible on angiograms. OCTA enables a histological assessment of the vascular structure of the retina. Blood flow is visible in the superficial vascular plexus, deep vascular plexus, at the level of the outer layers of the retina and in choriocapillaris [20] (see Fig. 6).

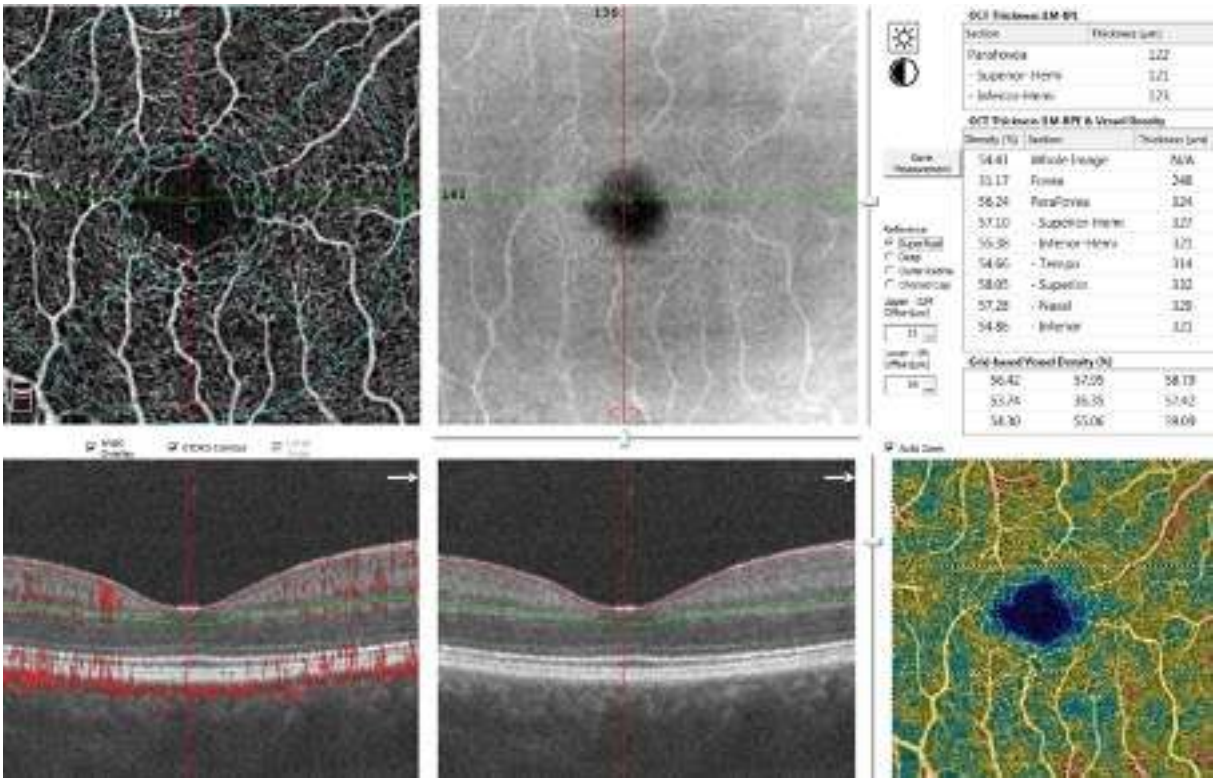

Fig. 6. OCTA assessment of the superficial retinal plexus, including detailed measurement and color map of macular vessel density.

Foveal avascular zone (FAZ) is a round capillary-free area within the macula visualized in OCTA scans. The FAZ area in healthy eyes is measured to be about 0.26 mm^2 in the superficial plexus and 0.49 mm^2 in the deep vascular plexus. Measurements of the FAZ zone using OCTA have been used in patients with microcirculatory deficiency such as diabetic retinopathy. Studies reveled that the FAZ zone increase in diabetic patients (see Fig. 7).

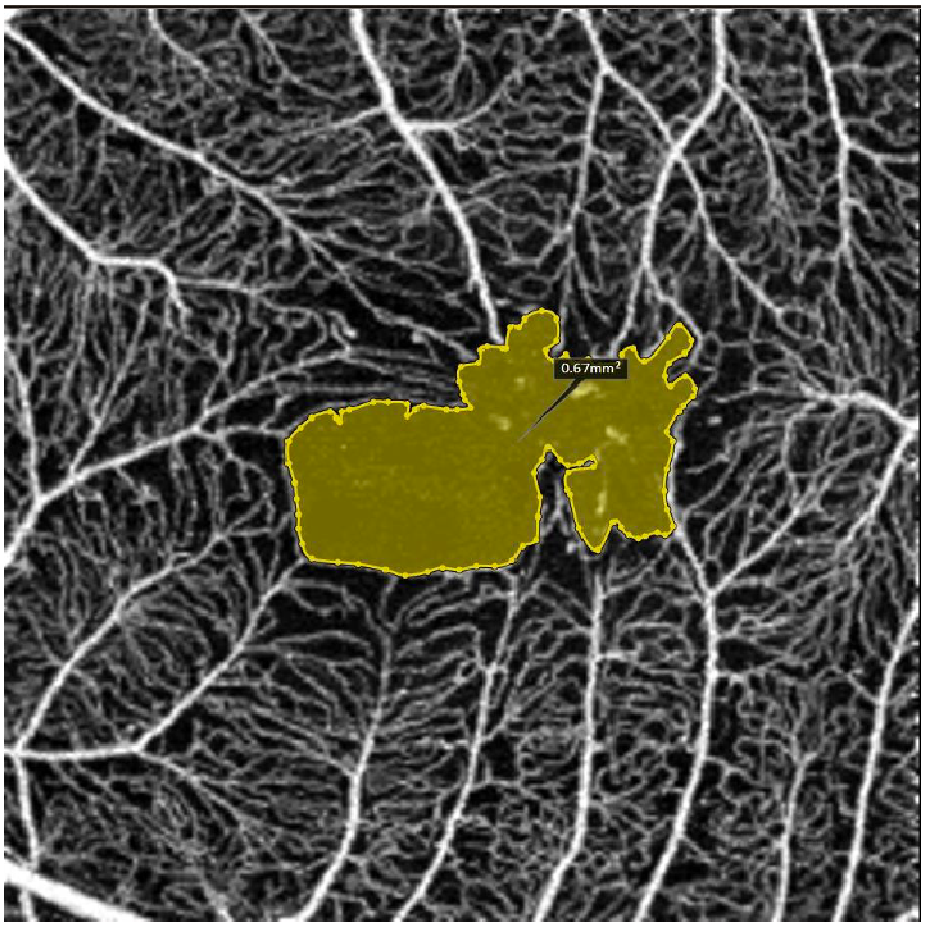

Fig. 7. OCTA showing foveal avascular zone area.

The outer retina is avascular in the healthy eye; hence the layer is most often visible as a homogeneous, dark background (no flow). Vessels in this layer can be observed only in pathological conditions, such as the macular neovascularization (MNV) in wet age–related macular degeneration (AMD) [2]. The layer of normal choriocapillaris exposes appears as a greyish grainy background. In pathological conditions, e.g. choroidal neovascularization, abnormal flow is visible at this level (see Fig. 8).

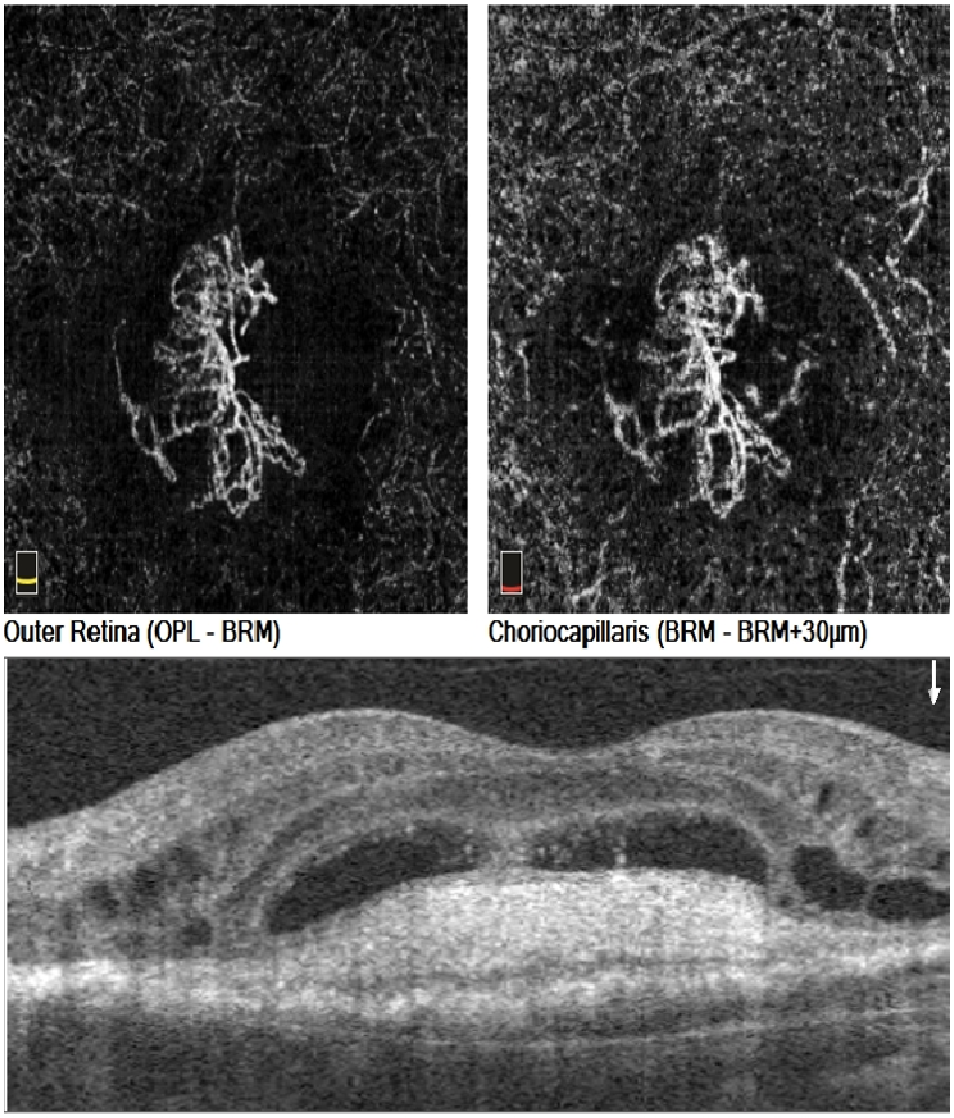

Fig. 8. OCTA image of pathological vessels at the level of outer retina (A) and choriocapillaries (B) in a patient with wet AMD. The OCT B–scan shows thickening of the retina with subretinal and intraretinal fluid and central macular neovascularization.

The main indications for OCTA include age-related macular degeneration, polypoidal choroidal vasculopathy and other causes of choroidal neovascularization such as myopia, central serous chorioretinopathy, angioid streaks and uveitis-related choroidal neovascularization. It is also a useful diagnostic tool in diabetic retinopathy, central retinal vein occlusion, central retinal artery occlusion. Furthermore, OCTA can be used in diagnostics of optic nerve pathologies for example in glaucoma [4,5,11,13]. Pathological vessels have an irregular caliber and course, form waves, bends and loops, so the blood stream may be interrupted. There may be connections between the superficial and deep weaves - shunts, rarely seen in healthy people. The background of the avascular regions is dark and smooth or slightly grainy (see Fig. 9 and Fig. 10).

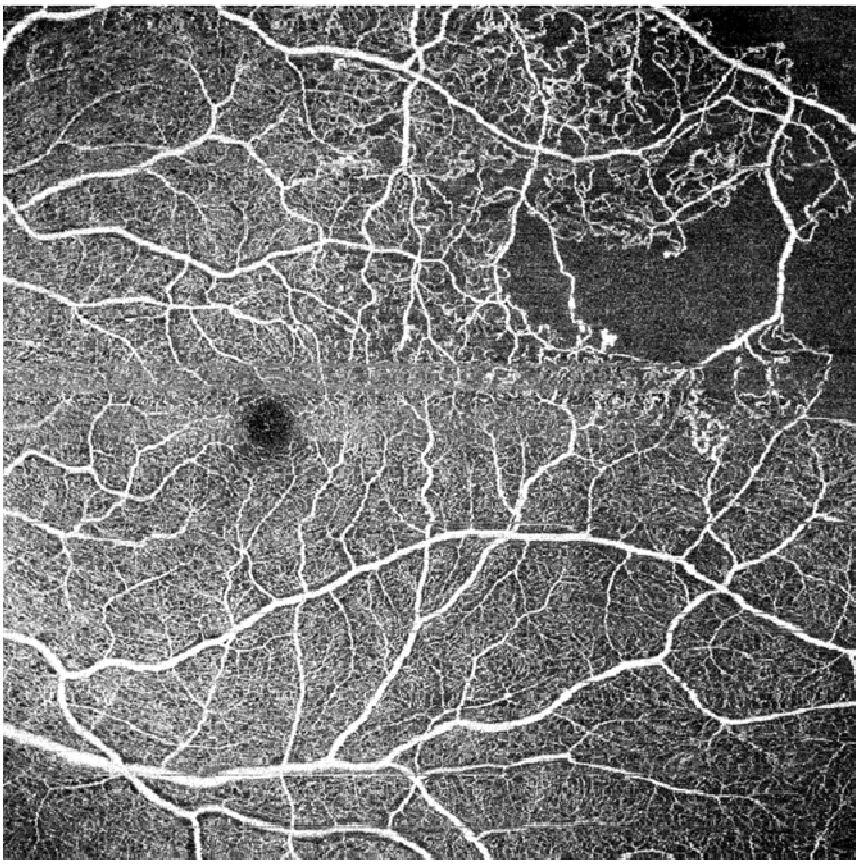

Fig. 9. OCTA image in a patient with branch retinal vein occlusion- dark areas of ischemia and irregular vessels are visible.

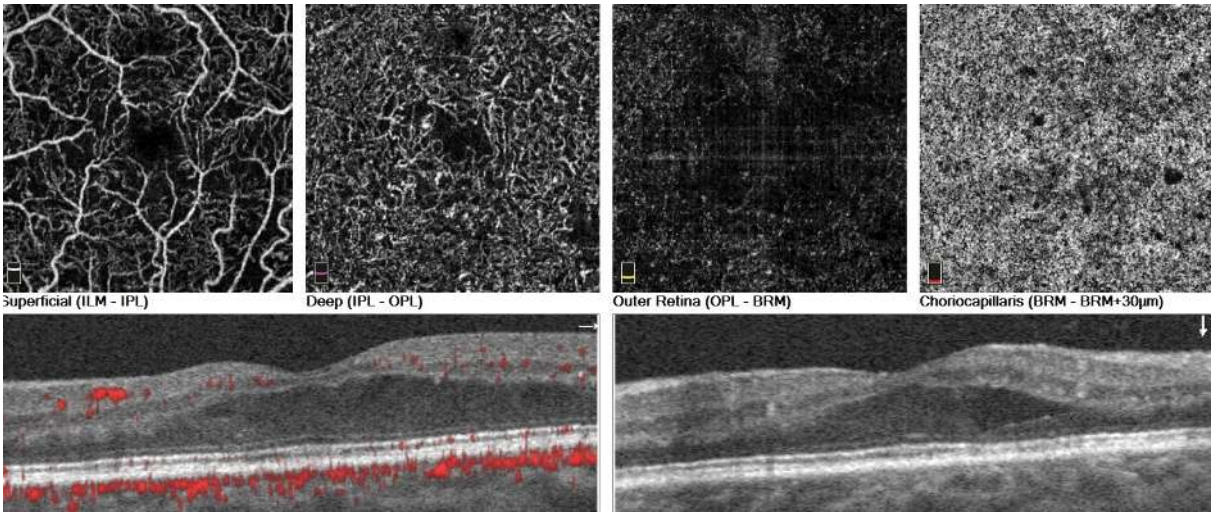

Fig. 10. OCTA image of the non-perfusion areas in superficial plexus and microaneurysms in deep vascular plexus in a diabetic patient. The OCT-B scans show thickening of the retina and intraretinal fluid.

The possibility of assessing the flow in the vessels of the optic nerve, both the larger ones and the peripapillary capillaries, makes OCTA a technique more and more popular in the diagnosis of glaucoma [9] (see Fig. 11).

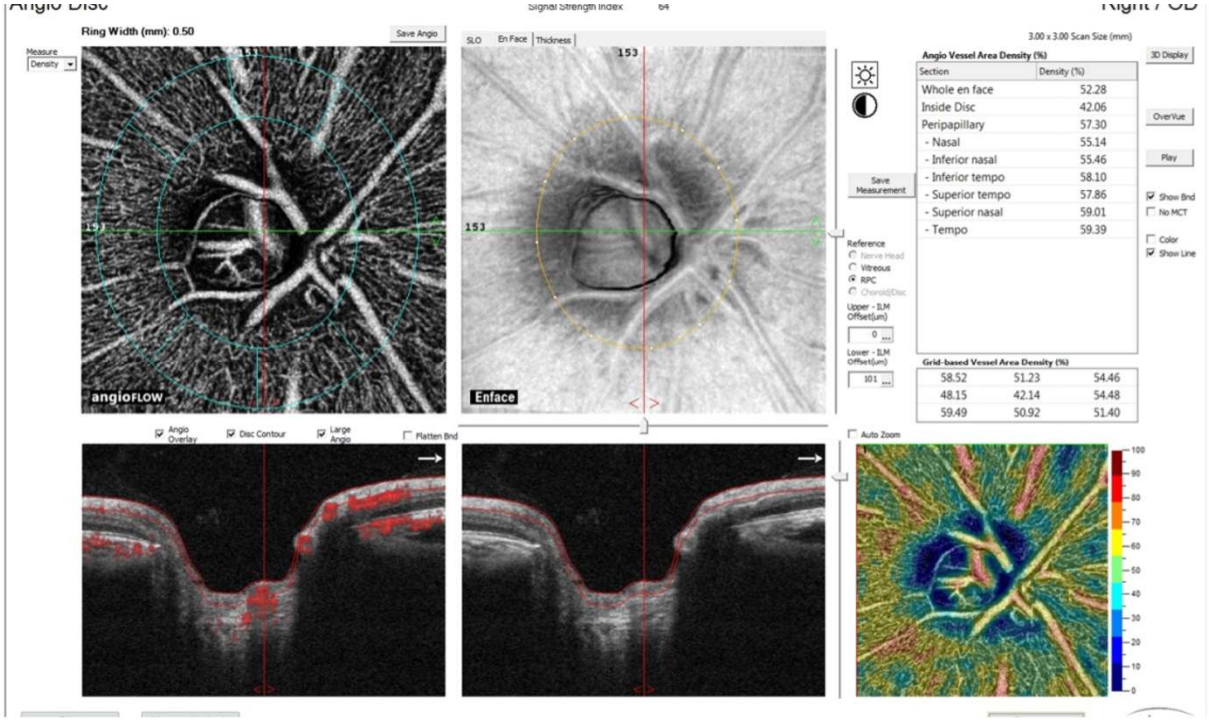

Fig. 11. The optic disc flow disturbance maybe visible even in preperimetric glaucoma.

OCTA is a part of the routine OCT using Angio Retina scans (for macular flow assessment) or Angio Disc scans (to assess optic disc flow) and takes a few seconds.

OCTA is an irreplaceable tool used to visualize and analyze changes in capillaries and pathological vessels in retinal diseases, glaucoma and other optic nerve neuropathies.

The method limitations are the same as that of standard optical coherent tomography. These include optical media opacities, poor fixation, too narrow pupil or nystagmus.

Moreover, the limitation of typical OCTA macular scans is that it provides visualization only the area of the posterior pole. OCTA scans cannot assess leakages that are typically visualized in fluorescein angiography. Moreover, the method provides limited information about actual blood flow, imagining mainly the vascular structure. In the future we may commonly use wide-field OCTA imaging that shows peripheral vascular changes and provides a wider field of imagining [21] (see Fig. 12).

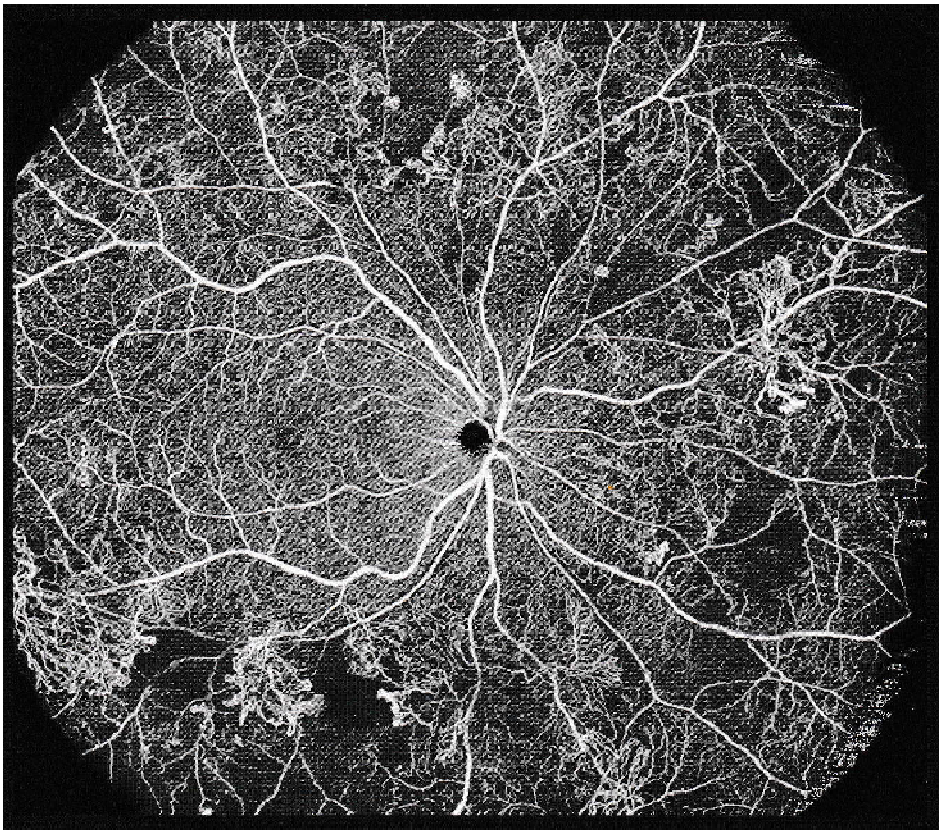

Fig. 12. Wide-field OCTA in a patient with diabetic retinopathy. (Courtesy of Prof. Hirano, MD. PhD. Shinshu Univ).

CONCLUSIONS

OCTA equals simultaneous angiography and high-resolution OCT. It enables early detection of pathologies within the vessels at different levels of the retina. OCTA as a non-invasive and repeatable test is commonly used in ophthalmology even in patients with worse cooperation.

AUTHORS' DECLARATION

Study Design: Katarzyna Paczwa, Joanna Gołębiewska. **Data Collection:** Katarzyna Paczwa, Joanna Gołębiewska. **Manuscript Preparation:** Katarzyna Paczwa, Joanna Gołębiewska. The Authors declare that there is no conflict of interest.

REFERENCES

1. Ahn SJ, Woo SJ, Park KH, et al. Retinal and choroidal changes and visual outcome in central retinal artery occlusion: an optical coherence tomography study. Am J Ophthalmol 2015; 159(4): 667-676.
2. Ameen AE, Cohen SY, Semoun O, et al. Type 2 neowascularization secondary to age-related macular degeneraction imaged by optical coherence tomography angiography. Retina 2015; 35: 2212–2218.
3. Cohen SM, Cohen ML, El-Jaballi F, et al. Optical coherence tomography findings in nonproliferative group 2A idiopathic juxtafoveal retinal teleangiectasis. Retina. 2007; 27: 59–66.
4. Gołębiewska J, Brydak-Godowska J, Moneta-Wielgoś J, et al. Correlation between choroidal neovascularisation shown by OCT angiography and choroidal thickness in patients with chronic central serous chorioretinopathy. J Ophthalmol 2017: 3048013.
5. Gołębiewska J, Olechowski A, Wysocka-Mincewicz M, et.al. Optical coherence tomography angiography vessel density in children with type 1 diabetes. PLoS One. 2017; 12(10): e0186479.
6. Hee MR, et al. Optical Coherence tomography of the human retina. Arch Ophthalmol 1995; 113(3): 325-3231.
7. Huang D, Swanson EA, Lin CP, et al. Optical Coherence Tomography. Science 1991; 254: 1178–1181.
8. Jia Y, Tan O, Tokayer J, et al. Split-spectrum amplitude-decorrelation angiography with optical coherence tomography. Optics Express 2012; 20: 4710.
9. Jia Y, Wei E, Wang X, et al. Optical coherence tomography angiography of optic disc perfusion in glaucoma. Ophthalmology 2014; 121(7): 1322-1332.
10. Kęcik D, Makowiec-Tabernacka M, Gołębiewska J, et al. Macular thickness and volume after uncomplicated phacoemulsification surgery evaluated by opticalcoherence tomography. A one-year follow-up. Neuroendocrinol Lett. 2009; 30(5): 610–614.
11. Kuehlewein L, An L, Durbin MK, et al. Imaging areas of retinal nonperfusion in ischemic branch retinal vein occlusion with swept-source OCT microangiography. Ophthalmic Surg Lasers Imaging Retina 2015; 46(2): 249-252.
12. Leung CK. Diagnosing glaucoma progression with optical coherence tomography. Curr Opin Ophthalmol 2014; 25(2): 104-111.

13. Lumbroso B, Huang D, Rispoli M, et al. Angio OCT in Everyday Ophthalmic Practice. Yaypee, New Delhi 2017.
14. Matsunaga D, Puliafito CA, Kashani AH. OCT angiography in healthy human subjects. Ophthalmic Surg Lasers Imaging Retina 2014; 45(6): 510–515.
15. Mendez N, Kommana SS, Szirth B. Khouri AS. Structural changes by spectral domain optical coherence tomography in patients with type 1 diabetes mellitus. J Diabetes Sci Technol. 2016; 10(2): 271–276.
16. Novotny HR, Alvis DL. A method of photographing fluorescence in circulating blood of the human retina. Abstract from Midwest ARVO Meeting. Am J Ophthalmol 1960 50: 176.
17. Paczwa K, Mędrzycka J, Gołębiewska J, Różycki R. Contemporary possibilities in the diagnostics of anterior and posterior eye diseases with the use of new –generation OCT. OphthaTherapy 2021; 8(2): 81-86.
18. Ristau T. Keane PA. Walsh AC, et al. Relationship between visual acuity and spectral domain optical coherence tomography retinal parameters in neovascular age–related macular degeneration. Ophthalmologica. 2014; 231(1): 37e44.
19. Spaide RF, Klancnik JM Jr., Cooney MJ. Retinal vascular layers tomography angiography. JAMA Ophthalmol 2015; 133: 45–50.
20. Savastano MC, Lumbroso B, Rispoli M. In vivo characterization of retinal vascularization morphology using optical coherence tomography angiography. Retina 2015; 35: 2196–2203.
21. Wei X, Hormel TT, Guo Y, Hwang TS, Jia Y. High-resolution wide-field OCT angiography with a self-navigation method to correct microsaccades and blinks. Biomed Opt Express. 2021; 11(6): 3234-3245. doi: 10.1364/BOE.390430.
22. Wojtkowski M. Bajraszewski T. Gorczyńska I, et al. Ophthalmic imaging by spectral optical coherence tomography. Am J Ophthalmol. 2004; 138(3): 412–419.